

Case Report A SCITECHNOL JOURNAL

Epstein-Barr Virus Associated Lymphoepithelioma-Like Carcinoma of the Esophagogastric Junction and Stomach: A Case Report and Review of the Literature

Elif Atag¹*, Seher Nazli Kazaz¹, Huseyin Salih Semiz¹, Ilkay Tugba Unek², Sulen Sarioglu³ and Tugba Yavuzsen²

Abstract

A 63-year-old man was admitted to our hospital with 2 months history of dysphagia. Endoscopic examination revealed an ulserovegetan tumor starting from distal esophagus and extending to the cardia. Pathological examination of the biopsy revealed an epithelial malignant tumor without further classification. The patient underwent a surgery following neo-adjuvant chemotherapy with oxaliplatin, 5-fluorouracil and leucoverin (FOLFOX) regimen. Postoperative pathological analyses showed high grade EBV-associated lymphoepithelioma-like carcinoma of the gastroesophagial junction and stomach. After surgery, we planned to administered 6 cycles of FOLFOX regimen as an adjuvant treatment. Lymphoepithelioma-like gastric carcinoma is a rare type of gastric carcinoma and has distinct clinic-pathologic characteristics, including male predominance, preferential location in the gastric cardia, lymphocytic infiltration, a lower frequency of lymph node metastases and more favorable prognosis. Surgical resection is the most effective treatment modality. Chemotherapy may be considered for patients who have high risk factors.

Keywords

Lymphoepithelioma-like carcinoma; Gastric cancer; EBV associated cancers

Introduction

Epstein-Barr virus (EBV) has been associated with the pathogenesis of a variety of lymphoproliferative disorders and several epithelial cancers, including undifferentiated nasopharyngeal carcinoma (UNPC; lymphoepithelioma). Lymphoepithelioma-like carcinomas (LELC) are tumors with morphologic features identical to UNPC that occur outside the nasopharynx [1]. These tumors have been reported in the salivary glands, tonsils, thymus, lungs, uterine cervix, skin, stomach, and liver [1], but rarely in the esophagus [2-5]. Lymphoepithelioma-like gastric carcinoma (LELGC) is also a rare type of gastric carcinoma and it was demonstrated that 1-4% of total gastric carcinomas were LELCs [6]. In this report we present an EBV-

*Corresponding author: Elif Atag, Department of Medical Oncolog, Dokuz Eylul University, Faculty of Medicine, Balcova 35330, Izmir, Turkey, Tel: +90 232 412 48 01; Fax: +90 232 277 23 03; E-mail: elifatag@gmail.com

Received: October 18, 2016 Accepted: November 03, 2016 Published: November 11, 2016

associated LELC of the esophagogastric junction and stomach and discuss this rare tumor with clinical and pathological features.

Case Report

A 63-year-old man with no co-morbid disease was admitted to our hospital with 2 months history of dysphagia. He visited emergency room with hematemesis one month ago and underwent endoscopic biopsy that showed squamous cell carcinoma at another hospital. His physical examination was unremarkable except his pale. Laboratory results revealed decreased hemoglobin (8.4 g/dl), hemotocrit (25.8%) and hypoalbuminemia (3.1 g/dl). Endoscopic examination revealed an ulserovegetan tumor starting from distal esophagus and extending to the cardia, fundus and proximal corpus of the stomach. The histopathological consultation of the previous biopsy at our hospital, revealed a malign tumor made up of cells with eosinophilic nucleoli and vesicular nucleus with distinct cytoplasms; forming sheets, without gland formation or keratinisation (Figure 1) and the tumor cells were positive for pankeratin and negative for K5/6 (-), CK7 (-), CK20 (-) actin:(-), pankeratin:(+), s100:(-), vimentin:(-), p40(-), p63 (-), napsin-A (-), CD56 (-), chromogranin-A (-), synaptophysin (-). Also mucicarmine was negative. Pathological examination of the biopsy revealed an epithelial malignant tumor without further classification. The histopathological diagnosis was the same in repeated biopsy (Figure 1).

The computer tomography showed that wall thickness of the distal thoracic esophagus and cardio-esophageal junction was increased and no distant metastases or obvious enlarged lymph nodes (Figure 2). The patient was evaluated by a multidisciplinary oncology team and on the basis of these findings; a surgery following neoadjuvant chemotherapy was planned. He received 6 cycles of oxaliplatin, 5-fluorouracil and leucoverin (FOLFOX) regimen, and then radical total gastrectomy was performed with distal esophageal resection and D2 lymph node dissection. Postoperative pathological analyses showed high grade EBV-associated lymphoepithelioma-like carcinoma of the gastroesophagial junction and stomach. The in situ hybridization for EBV-encoded small RNAs (EBR) showed intensive positivity. No lymph node metastasis was found on the regional lymph node and surgical margins were clear. Tumor invaded the

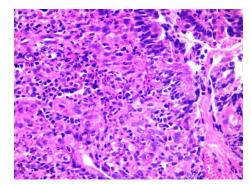

Figure 1: Gastric biopsy; a malign tumor made up of cells with eosinophilic nucleoli and vesicular nucleus with distinct cytoplasm; forming sheets, without gland formation or keratinisation, intermingled inflammation is conspicuous (H&EX40).



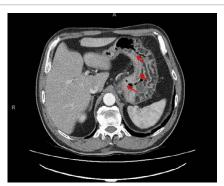

Figure 2: Computer tomography image of the tumor on the horizontal plane.

subserosal connective tissue and staged as (ypT3N0M0) according to the WHO classification of tumors 2010 (Figures 3 and 4). After surgery, we planned to continue 6 cycles of FOLFOX regimen as an adjuvant treatment.

Discussion

EBV-associated gastric carcinoma (EBVaGC) is a subtype of gastric cancers that is defined by monoclonal proliferation of tumor cells with latent EBV infection. Approximately 10% of the all gastric cancers have EBV infection. Recent studies showed that EBV causes some genetic and epigenetic changes in cells and these contribute to EBVaGC carcinogenesis [7]. There are 3 histological subtypes of EBVaGC; typical LELC, Crohn's disease-like lymphocytic reaction (CLR), and conventional adenocarcinoma. Song et al. [8] reported 123 EBV-associated GCs and 43.1% were LELC.

The clinical presentations of LELGC are not different than other gastric cancers. Endoscopic and radiologic features are also similar. Pathological and immunohistochemical findings provide the diagnosis but it is hard to recognize LELGC with biopsy specimens because of the stromal lymphocyte infiltration. This infiltration may obscure the neoplastic epithelial component. In our case, two biopsies were performed and both were reported as epithelial malignant tumor by two different pathologists. Finally, postoperative pathological analyses showed the accurate diagnosis. Similarly, Wang et al. [9] reported a LELGC and their patient's first biopsy was reported as inflammatory changes, the second one was adenocarcinoma and surgical specimen showed LELGC. LELC should be kept in mind during biopsy evaluation and EBER in situ hybridization should be part of the diagnostic protocol, especially if there are problems with the classification of the tumor histology and immune profile.

EBVaGCs have distinct clinic-pathologic characteristics, including male predominance, preferential location in the gastric cardia or postsurgical gastric stump, lymphocytic infiltration, a lower frequency of lymph node metastases, perhaps a more favorable prognosis, and a diffuse type of histology in most but not all series [7,8,10]. Song et al. [8] compared 123 EBV-associated gastric cancers (GC) with 405 EBV-negative GCs. This study showed that patients with EBV-associated GC had longer survival times than controls (p<0.004) upon univariate analysis; this difference was not significant in a multivariate analysis. They investigated in this study whether the survival advantage of LELC is related to the EBV infection itself or to associated inflammatory immune responses. They found that prognosis of EBV-associated GCs depends on the patient's inflammatory response. The rate of 12-year disease free survival in patient with LELGC was reported to be approximately 95% in this study.

It is generally accepted that multimodality therapy, including surgical resection is most effective for these tumors regardless of location. There is no data or recommendation on literature about which patients should receive adjuvant or neoadjuvant chemotherapy. Huang et al. [10] compared 52 EBV associated GC cases with 968 EBV-negative cases in their study and they reported that EBV associated GC cases with a tumor size >5 cm, non-LELC, or lymph node ratio >0.15 had a worse overall survival. These prognostic factors; tumor size, LELC classification and lymph node ratio may be considered when selecting high-risk patients for adjuvant treatment. In our case, we did not know accurate histological subtype of gastric cancer before surgery and administered neoadjuvant chemotherapy with FOLFOX regimen because of clinical T3N0 stage. After surgery, pathological analyses revealed a large of tumor which is bigger than 5 cm (9×9×2.5 cm) and pathological T3N0. Response to neoadjuvant chemotherapy was reported as minimal by pathologist. In the light of current literature we consider that the patient has a high-risk and decided to continue perioperative chemotherapy. In this manner, the disease did not progress during neoadjuvant chemotherapy and we probably treated the micro metastases.

Conclusion

We present a case of Epstein-Barr virus associated LELC of the esophagogastric junction and stomach which has high risk factors. This type of tumors is seen very rarely. LELGCs have distinct clinic-pathologic characteristics, including male predominance, preferential location in the gastric cardia or postsurgical gastric stump, lymphocytic infiltration, a lower frequency of lymph node metastases, perhaps a more favorable prognosis. The diagnosis of the LELGC in biopsy specimen is difficult due to the stromal lymphocytic

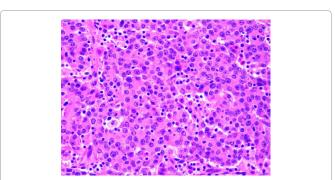

Figure 3: Gastroesophagectomy Spescimen; similar cells identified at the biopsy forming the malignant tumor (H&EX400).

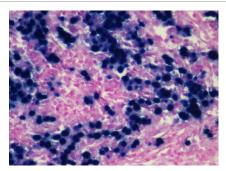

Figure 4: Strong Ebstein Barr Virus RNA (EBER) positivity or the malignant tumor cells. EBER Chromagene in situ hybridization (CISH)X40).

doi: 10.4172/2324-9110.1000171

infiltration. Surgical resection is the most effective treatment modality. The type of treatment should be evaluated case by case basis. The risk factors should be considered in the identification of high-risk patients. Chemotherapy may be considered for patients have high risk factors.

References

- lezzoni JC, Gaffey MJ, Weiss LM (1995) The role of Epstein-Barr virus in lymphoepithelioma-like carcinomas. Am J Clin Pathol 103: 308-315.
- Mori M, Watanabe M, Tanaka S, Mimori K, Kuwano H, et al. (1994) Epstein-Barr virus—associated carcinomas of the esophagus and stomach. Arch Pathol Lab Med 118: 998-100.
- Parra P, Aguilar J, Lopez-Garrido J, Meléndez B, Merino E, et al. (1999) Primary esophageal lymphoepithelioma. Tumori 85: 519-522.
- Sashiyama H, Nozawa A, Kimura M, Nomura E, Tamaru JI, et al. (1999) Case report: A case of lymphoepithelioma-like carcinoma of the oesophagus and review of the literature. J Gastroenterol Hepatol 14: 534-539.

- Yamada T, Tatsuzawa Y, Yagi S, Fujioka S, Kitagawa S, et al. (1999) Lymphoepithelioma-like esophagealcarcinoma: Report of a case. Surg Today 29: 542-544.
- Xu Q, Du J, Liu B (2016) Lymphoepithelioma-like gastric carcinoma located in the lesser curvature of the gastric body: A case report and review of the literature. Mol Clin Oncol Mar 4: 405-408.
- Shinozaki-Ushiku A, Kunita A, Fukayama M (2015) Update on Epstein-Barr virus and gastric cancer (review). Int J Oncol 46: 1421-1434.
- Song HJ, Srivastava A, Lee J, Kim YS, Kim KM, et al. (2010) Host inflammatory response predicts survival of patients with Epstein-Barr virusassociated gastric carcinoma. Gastroenterology 139: 84-92.
- Wang ZH, Zhao JJ, Yuan Z (2016) Lymphoepithelioma-like gastric carcinoma: A case report and review of the literature. World J Gastroenterol 22: 3056-3061.
- Huang SC, Ng KF, Chen KH, Hsu JT, Liu KH, et al. (2014) Prognostic factors in Epstein-Barr virus-associated stage I-III gastric carcinoma: Implications for a unique type of carcinogenesis. Oncol Rep 32: 530-538.

Author Affiliations

Top

¹Department of Medical Oncology, Dokuz Eylul University, Faculty of Medicine, Izmir, Turkey

²Department of Medical Oncology, Dokuz Eylul University, Institute of Oncology, Izmir, Turkey

³Department of Pathology, Dokuz Eylul University, Faculty of Medicine, Izmir, Turkey

Submit your next manuscript and get advantages of SciTechnol submissions

- 80 Journals
- 21 Day rapid review process
- 3000 Editorial team
- 5 Million readers
- ♦ More than 5000 facebook
- Quality and quick review processing through Editorial Manager System

Submit your next manuscript at • www.scitechnol.com/submission