



Case Report

A SCITECHNOL JOURNAL

Orally Administered Multiple Dose Saltikva (*Salmonella*-IL2) in Conjunction with Folfirinox in a Patient with Stage IV Pancreatic Cancer: A Case Report

Gerald Batist¹, Joo Yeoun Park¹, Jeremy Drees², Takashi Kangas^{3,4} and Daniel Saltzman^{3,4*}

Abstract

Compassionate use of Saltikva was sought for a patient with stage 4, metastatic pancreatic cancer. Approval was granted for an n=1 multiple dose (every 2 week) trial with concomitant FOLFIRINOX. Now, at 15 months, this patient has not experienced any toxicity to Saltikva, continues therapy, has normalized CA19-9 levels, maintained her immunologic cell populations despite cytotoxic chemotherapy, demonstrated a strong NK cell response, and has a radiologic regression of metastatic tumor burden with a complete absence of tumor activity by PET scan.

Keyword

Saltikva; *Salmonella*-IL2; Folfirinox; Pancreatic cancer

Introduction

Microbial-based cancer therapeutics have become an attractive strategy for cancer therapy because of the intrinsic immune enhancing and cancer targeting properties [1,2]. We have developed an attenuated strain of *Salmonella typhimurium* that is non-toxic, orally administered and engineered to carry the human gene for IL-2 (renamed *Salmonella*-IL2 or Saltikva) to impart an immunologically mediated tumor cell kill within the tumor microenvironment [3-6].

Although initial experience in the published literature has been mixed with microbial based cancer therapies, a recent Phase I dose escalation study demonstrated the safety of orally administered, attenuated Saltikva (*Salmonella*-IL2) to patients with metastatic carcinoma [7]. Although these patients did not demonstrate a survival advantage with a single dose of Saltikva, a significant surge in their NK cell population was observed. In addition, a recent study in companion dogs with metastatic osteosarcoma receiving *Salmonella*-IL2 with concomitant chemotherapy demonstrated a strong therapeutic benefit based on preclinical evidence of synergy between *Salmonella*-IL2 and doxorubicin [8,9].

Thus, with the absence of toxicity and immunologic response with one oral dose of *Salmonella*-IL2 in this Phase 1 human trial coupled with a 22% complete response rate in dogs with osteosarcoma administered 6 doses of *Salmonella*-IL2 with standard of care doxorubicin every 3 weeks at 500 days, and the recent publication demonstrating synergy with chemotherapy and *Salmonella*-IL2; a patient with metastatic pancreas cancer individually sought out the possibility of receiving *Salmonella*-IL2 in addition to her standard of care chemotherapy.

Case Report

IB is a 70-year-old female with a past medical history of hypercholesterolemia presented with a several week history of abdominal pain and bloating. Workup eventually elucidated a 3.9 × 5.7 cm mass in the tail of the pancreas with invasion of the splenic hilum and left adrenal gland. In addition, there were multiple metastatic nodules in the lungs and liver. Subsequent fine needle aspiration and biopsy confirmed the diagnosis of Stage 4 pancreatic ductal adenocarcinoma. She was immediately started on the FOLFIRINOX regimen of leucovorin, 5-fluorouracil, irinotecan and oxaliplatin administered every 2 weeks. Well aware of her prognosis of a median survival of 11.1 months, the patient reached out for the possibility of adding *Salmonella*-IL2 to her treatment regimen. Thus, 5 months after starting the chemotherapeutic regimen, receiving approval for a n=1 investigational new drug application from Health Canada and approval from the Research Ethics Board (REB) of the Jewish General Hospital and the faculty of medicine research of McGill University in Montreal, Quebec, Canada; the patient started a regimen of every 2 week oral *Salmonella*-IL2 given concomitantly with her chemotherapy for a total of 6 cycles. If a response was noted, the treating oncologist could opt for continued administration of *Salmonella*-IL2 every 2 weeks indefinitely. To evaluate the patient's response and to monitor for potential toxicity, scheduled visits with her oncologist included the following: CA19-9 evaluation, complete blood count, comprehensive metabolic panel, periodic MRI of chest and abdomen, and blood drawn for flow cytometric analysis sent to MD Bioscience, Oakdale, MN.

Upon diagnosis, the patient's CA19-9 level was markedly elevated and there was a response to FOLFIRINOX over 5 months with a plateauing of the CA19-9 level to 75-100 kU/L for one month (Figure 1). In addition, by month 6 she began to experience severe neurotoxicity from oxaliplatin as manifested by absence of feeling in both her hands and feet, therefore it was stopped. At month 5, *Salmonella*-IL2 was added to her treatment regimen and by the 6th month, her CA19-9 normalized and has now stayed in the normal range for the last 11 months. Furthermore, periodic magnetic resonance imaging revealed overall reduction in size of the primary pancreatic mass from 5.4 × 3.4 cm to 4.9 × 2.2 cm. In addition, there were interval decreases in the size of the hepatic metastases from an average of 1.7 cm in greatest dimension to 1.1 cm. The MRI also revealed that there were no new metastatic lesions in the liver or elsewhere and the signal intensity of these metastatic deposits was appreciably much less than when the patient initially presented. Lastly, flow cytometric analysis of peripheral blood performed every two weeks prior to administration of systemic chemotherapy has demonstrated a significant increase in

*Corresponding author: Daniel Saltzman, Professor of Surgery and Pediatrics, AS Leonard Endowed Chair in Pediatric Surgery, Chief, Division of Pediatric Surgery, University of Minnesota Medical School, U.S.A. Tel: (612)626-4214; E-mail: saltz002@umn.edu

Received: May 05, 2020 Accepted: May 17, 2020 Published: June 02, 2020

the CD56^{bright} NK cells when compared to baseline. CD4 T cells also have demonstrated a significant increase however; there has been no decrease in the other major cell populations despite the cytotoxic

chemotherapy (Figures 2 and 3). Lastly, although there was no PET scan obtain at diagnosis, a scan obtained at month 14 did not demonstrated any metabolic activity in the metastatic tumor deposits.



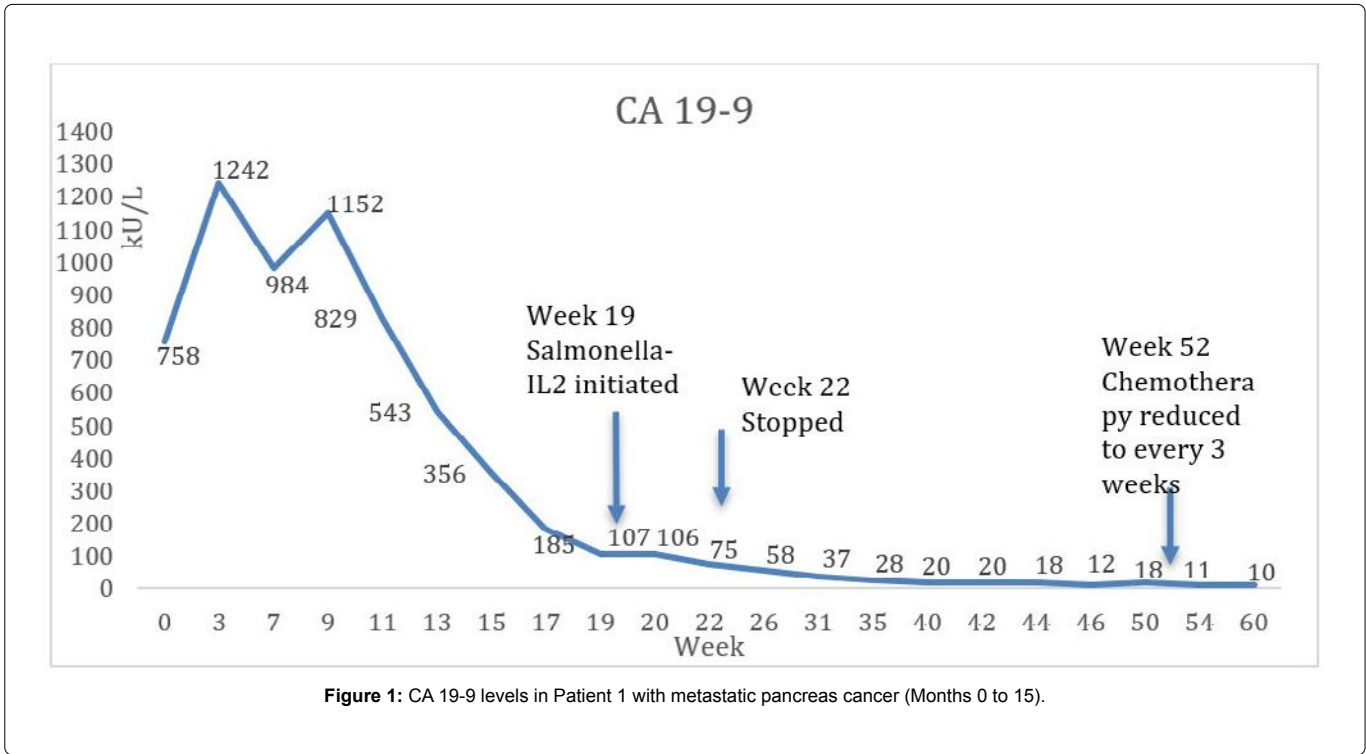

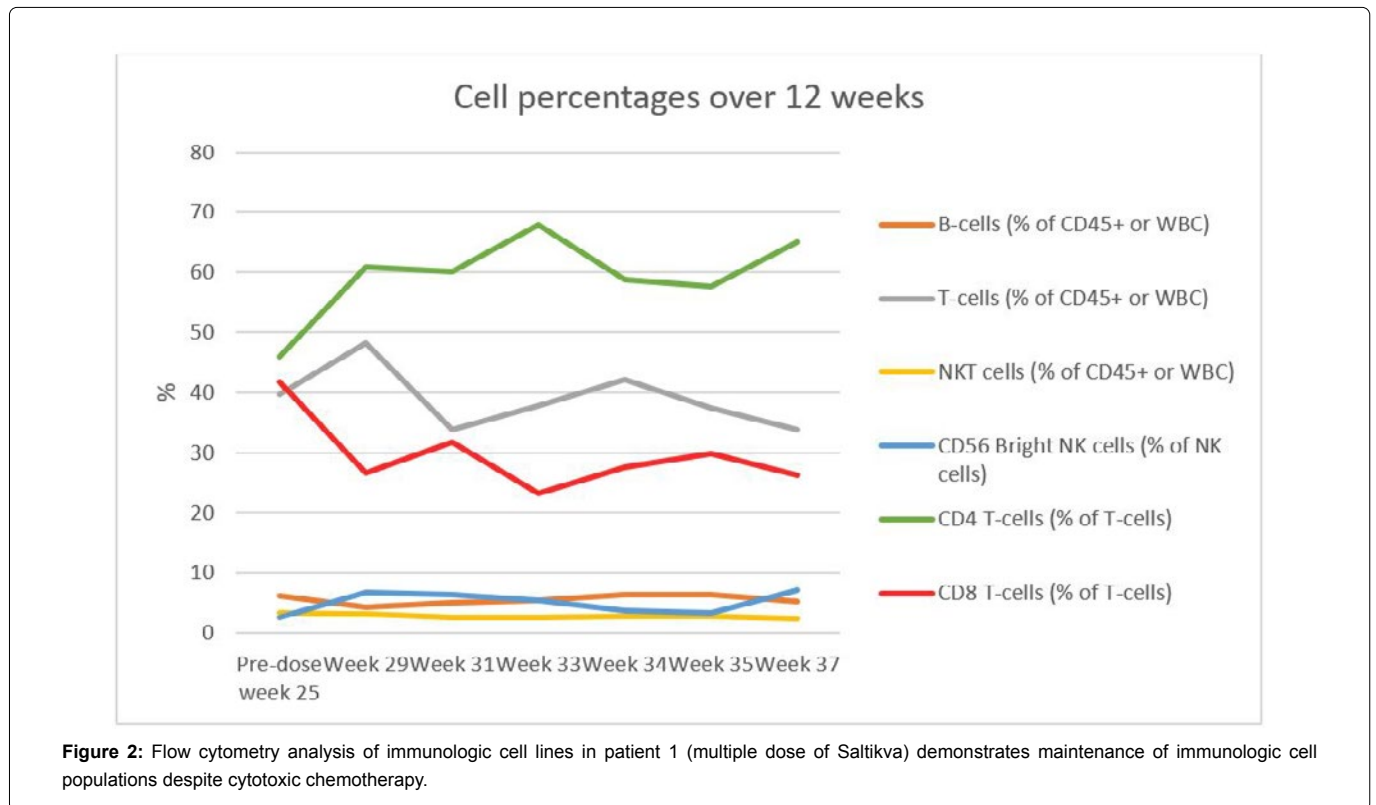

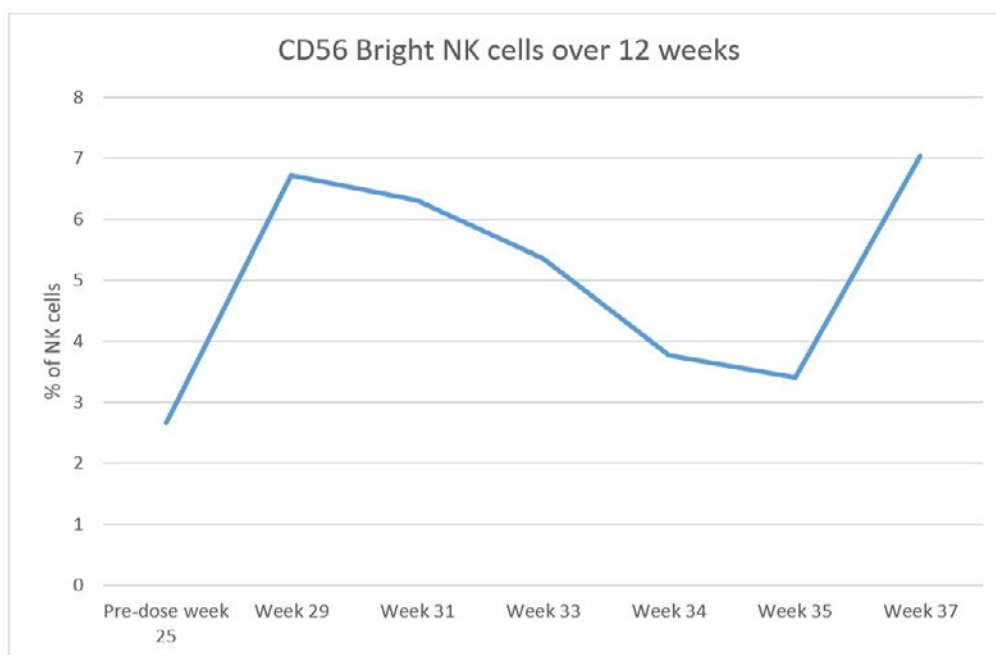

Figure 3: Statistically significant increase in CD56 bright NK Cells when compared to baseline.

Discussion

The patient has not reported any adverse effects from the *Salmonella*-IL2. Namely she has not had any fevers, diarrhea, nausea, or vomiting. Stool cultures obtained after an episode of diarrhea at approximately week 48 did not reveal the presence of *Salmonella*. Typically, treatment of metastatic pancreatic cancer with FOLFIRINOX demonstrates a therapeutic response for approximately 6 to 8 months and then the majority of patients experience a significant progression of their disease with median survival of 11.1 months [10-12]. In this case, despite eliminating oxaloplatin because of the neurotoxic side effects, now at month 15, the patient continues to feel well and is vigorously participating in activities of daily living. Furthermore, given this response seen in her CA19-9 levels and radiologic response, it was decided to continue *Salmonella*-IL2 for the time being.

Conclusion

In addition, this report outlines the first use of *Salmonella*-IL2 in a multiple dosing strategy in a patient with metastatic pancreas cancer. Pre-clinical studies demonstrated synergism between *Salmonella*-IL2 and doxorubicin and various mechanisms for this synergism have been suggested. This patient demonstrated a significant increase in CD56^{bright} NK cells, which have been shown to be one of the major subsets infiltrating some cancers and upon cytokine stimulation of this cell line, can undergo a significant differentiation into a highly cytotoxic NK cell. Despite having to stop a major component of the chemotherapeutic strategy, namely oxaloplatin, flow cytometry revealed that immunologic cell populations have been maintained. With these encouraging results, an expanded multiple dose Phase II trial of *Salmonella*-IL2 trial of up to 60 patients with metastatic pancreas cancer will be initiated.

References

1. Forbes NS, Coffin RS, Deng L, Evgin L, Fiering S, et al. (2018) White paper on microbial anti-cancer therapy and prevention. J Immunother Cancer 6: 78.
2. Forbes NS (2010) Engineering the perfect (bacterial) cancer therapy. Nature Rev Cancer 10: 785-794.
3. Heise CP, Saltzman DA, Hasz DE, Zebede M, Kelly SM, et al. (1996) Attenuated *Salmonella typhimurium* containing interleukin-2 decreases number of MC-38 hepatic metastases: A novel anti-tumor agent. Cancer Biother Radiopharm 11: 145-153.
4. Saltzman DA, Katsanis E, Hasz DE, Vigdorovich V, Curtiss III RE, et al. (1997) Anti-tumor mechanisms of attenuated *Salmonella typhimurium* containing the gene for human interleukin-2. J Pediatr Surg 32: 301-306.
5. Saltzman DA (2005) Cancer immunotherapy based on killing of *Salmonella typhimurium* infected tumor cells. Exp Opin Biol Ther 5: 443-449.
6. Gniadek TJ, Augustin L, Schottel J, Leonard AS, Saltzman DA, et al. (2020) Phase I, Dose escalation, single dose trial of oral attenuated *Salmonella typhimurium* containing human IL-2 in patients with metastatic gastrointestinal cancers. J Immunother.
7. Fritz SE, Henson MS, Greengard E, Winter AL, Stuebner KM, et al. (2016) A phase I clinical study to evaluate safety of orally administered, genetically engineered *Salmonella enterica* serovar typhimurium for canine osteosarcoma. Veter Med Sci 2: 179-190.
8. Saltzman DA, Augustin LB, Leonard AS, Mertensotto M, Schottel J (2017) Low dose chemotherapy combined with attenuated salmonella significantly reduces tumor burden and is less toxic than high dose chemotherapy in an autochthonous murine model of breast cancer. Surgery 163: 509-514.
9. Conroy T, Desseigne F, Ychou M (2011) FOLFIRINOX versus gemcitabine for metastatic pancreatic cancer. N Engl J Med 364: 1817-1825.
10. Thibodeau S, Voutasidakis IA (2018) FOLFIRINOX chemotherapy in metastatic pancreatic cancer: A systematic review and meta-analysis of retrospective and phase II studies. J Clin Med 7: 1-11.

11. Rombouts SJ, Mungroop TH, Heilmann MN, van Laarhoven HW, Bursch OR, et al. (2016) FOLFIRINOX in locally advanced and metastatic pancreatic cancer: A single centre cohort study. *J Cancer* 7: 1861-1866.
12. Carrega P, Feriazzo G (2017) Natural killers are made not born: How to exploit NK cells in lung malignancies. *Frontiers Immunol* 8: 1-7.

Author Affiliations

[Top](#)

¹McGill Centre for Translational Research in Cancer, Segal Cancer Centre, Jewish General Hospital, Montreal, Quebec, Canada

²MD Biosciences Inc., Oakdale, MN, U.S.A.

³Department of Surgery, Division of Pediatric Surgery, University of Minnesota, U.S.A.

⁴Salspera LLC, Oakdale, MN, U.S.A.

Submit your next manuscript and get advantages of SciTechnol submissions

- ❖ 80 Journals
- ❖ 21 Day rapid review process
- ❖ 3000 Editorial team
- ❖ 5 Million readers
- ❖ More than 5000 
- ❖ Quality and quick review processing through Editorial Manager System

Submit your next manuscript at • www.scitechnol.com/submission
